



Cat-Scratch Disease: Unusual Perivascular Chorioretinal Lesions

Ozlem Sahin

Department of Ophthalmology/Uveitis and Ocular Immunology, DunyaGoz Hospital, Ankara, Turkey

ABSTRACT

This study is a case report of bilateral perivascular chorioretinal lesions associated with *Bartonella henselae*. A 37-year-old woman presented with headache and blurred vision in both eyes aggravating occasionally during five years. She was otherwise healthy, with best-corrected visual acuities were 20/20 in both eyes. History of close contact with cats was more than merely eye-catching upon examination of her fundus. In both eyes, fundi were coated with yellow-brown pigmented perivenous chorioretinal lesions along the superotemporal and inferotemporal vascular arcades and their branches. The perivenous lesions were associated with vascular fibrous bands and corresponding changes in vascular calibers. There were no associated intraocular inflammatory signs in both eyes. The serologic tests confirmed the diagnosis of cat-scratch disease. The patient received no treatment, and she was followed for three years without any signs of ocular inflammation

KEY WORDS

Bartonellahenselae; Cat-scratch Disease; Retinal Vascular Lesions; Chorioretinal Lesions

©2014, Med Hypothesis Discov Innov Ophthalmol.

This is an open-access article distributed under the terms of the Creative Commons Attribution NonCommercial 3.0 License (CC BY-NC 3.0), which allows users to read, copy, distribute and make derivative works for non-commercial purposes from the material, as long as the author of the original work is cited properly.

Correspondence to:

Dr. Ozlem Sahin, Department of Ophthalmology/Uveitis and Ocular Immunology, DunyaGoz Hospital, Tunus Street, 28, Kavaklidere, Ankara, Turkey; Tel: +903124167000; Fax: +903124179337; E-Mail: ozlem1158@yahoo.com

INTRODUCTION

Bartonella henselae (*B. henselae*) is a fastidious, intracellular, gram-negative alphaproteobacterium that predominantly infects mammalian erythrocytes and endothelial cells, causing long-lasting intraerythrocytic bacteremia (1, 2). *B. henselae* may affect immunocompetent or immunocompromised individuals of all ages. It is known as the causative agent of the cat-scratch disease (CSD) (3).

The major host reservoirs for *B. henselae* are cats (3). Transmission to humans might occur with contact with cats or cat-related trauma (4). Other possible vectors for

B. henselae infection are ticks and biting flies (4). Cat-scratch disease is a self-limiting illness characterized by regional lymphadenopathy, fever, and small skin lesions (3). From 5 to 25% of *B. henselae* infections may manifest as a systemic form, with the ocular bartonellosis being the most common systemic manifestation (5).

The most common ocular presentation is reported as the part of Parinaud's oculoglandular syndrome, the unilateral neuroretinitis (5). Other ocular presentations include neuroretinitis, retinochoroiditis, retinal vascular occlusions, vasculitis, vitritis, anterior uveitis, intermediate uveitis, and posterior uveitis (6-10). The



purpose of this study is to describe the unusual perivascular chorioretinal lesions associated fibrous bands along the intraocular vessel walls; highlighting the changes in vascular caliber without any signs of intraocular inflammation.

CASE REPORT

An otherwise healthy 37-year-old woman presented with headache and occasionally aggravated blurred vision in both eyes lasting for five years.

Her best-corrected visual acuities (BCVA) were 20/20 in both eyes and bilateral intraocular pressures (IOP) were normal. Anterior segments were uneventful in both eyes with no intravitreal cells. Fundus examination of the right eye revealed a yellow-brown perivascular lesion lesser than $\frac{1}{2}$ of disc diameter (DD) in size along the superotemporal arcade. This lesion was associated with fibrous bands along the vessel wall (Fig. 1A). Another lesion was also yellow-brown perivascularly located, ranging from less than $\frac{1}{2}$ up to 2 DD in size, along the inferotemporal vascular arcade associated with fibrous bands along the vessel wall (Fig. 1B). Fundus examination of the left eye disclosed fibrous bands along the superotemporal and inferotemporal vascular arcades (Fig. 1C), and yellow-brown pigmented perivascular chorioretinal lesions less than $\frac{1}{2}$ and 2 DD in size along the superotemporal vascular arcade associated with fibrous bands along the vessel wall (Fig. 1D). In the anamnesis, she mentioned history of close contact with cats, although, no cat-related trauma.

Fundus autofluorescence (FAF) of the right eye revealed a homogenous increase in autofluorescence corresponding to the chorioretinal lesions along the superotemporal and inferotemporal vascular arcades (Fig. 2 A, B). Fundus autofluorescence of the left eye revealed a homogenous increase in autofluorescence corresponding to the chorioretinal lesions along the superior vascular arcades (Fig. 2 C, D). Fundus fluorescein angiography (FFA) of the right eye showed perivenous location of the lesions commencing with appearance at arteriovenous and late venous phases indicating changes in vascular caliber around the lesions (Fig. 3 A, B, C). Fundus fluorescein angiography of the left eye revealed perivenous lesions beginning to appear at arteriovenous and late venous phases (Fig. 3 D, E, F), establishing

changes in vascular caliber (Fig. 3 D, F) with formation of vascular loops along the superonasal vascular branch (Fig. 3 E).

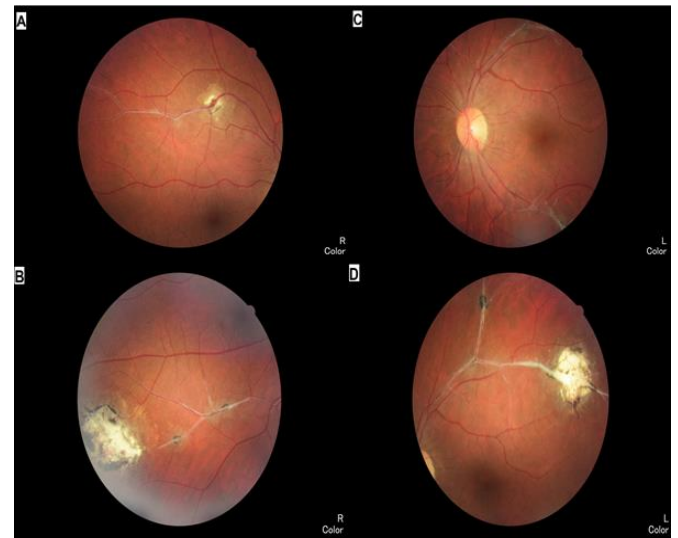

Figure 1. Color fundus photographs of the right (A), (B) and the left (C), (D) eyes displaying yellow-brown perivascular lesions ranging from less than $\frac{1}{2}$ to 2 DD in size down the superotemporal and inferotemporal vascular arcades, coupled by fibrous bands along the vessel walls.

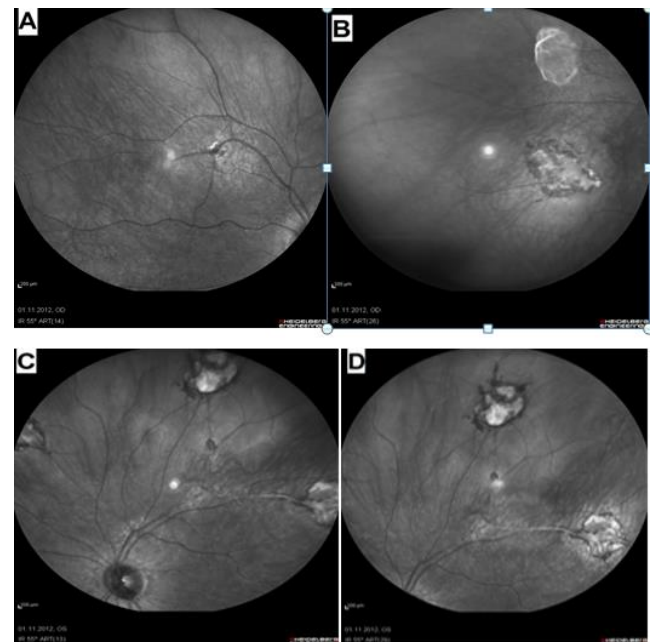

Figure 2. Fundus autofluorescence of the right (A), (B) and the left (C), (D) eyes showing the homogenous increase in autofluorescence corresponding to the perivascular chorioretinal lesion areas.

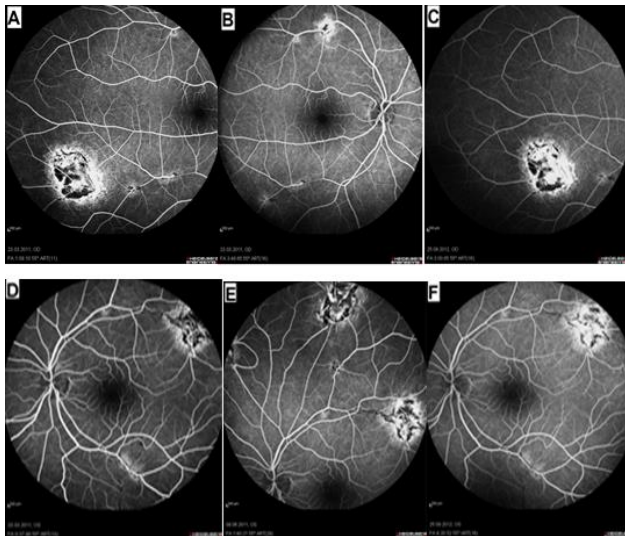

Figure 3: Fundus fluorescein angiography of the right (A), (B) and (C), as well as the left (D), (E) and (F) eyes disclose perivenous location of the lesions along the superotemporal and inferotemporal vascular arcades associated with staining both at arteriovenous, (A, B, D, E) and late venous phases (C, F) in both eyes. Changes in vascular calibers along the inferotemporal vascular arcade,(A) and superotemporal vascular arcade (B) in the right eye, changes in vascular calibers along the inferotemporal arcade, and vascular occlusion along the superotemporal arcade (D, F) associated with loop vessel formation (E) in the left eye are disclosed.



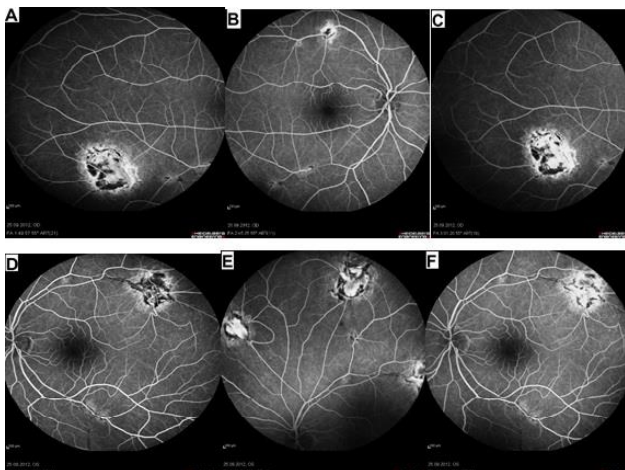

Figure 4. Fundus fluorescein angiography of the right (A), (B) and (C), and the left (D), (E) and (F) eyes at the 3rd year of follow-up. Note the stability of inactive perivenous chorioretinal lesions in both eyes.

Down the superotemporal vascular arcade occlusion of the blood flow could be seen around the lesion (Fig. 3 E, F). There was no leakage at the macula at arteriovenous and late venous phases in both eyes (Fig. 3 A, B, D, E, F).

The investigative serological tests were negative except for a positive serological titer for *B. henselae* Ig G which was positive over 1:256 dilution, and a negative titer for *B. henselae* Ig M. Thus, the patient was diagnosed as having bilateral perivenous chorioretinal lesions with vascular fibrosis and occlusion associated with CSD. The patient was followed for three years without treatment, and neither activation of the lesions on FFA (Fig. 4 A-F), nor were intraocular inflammatory signs observed during her follow up in both eyes.

DISCUSSION

Posterior segment manifestations of ocular bartonellosis include neuroretinitis, intermediate uveitis, focal retinal vasculitis, retinitis, branch retinal arteriolar or venular occlusions, vitreous hemorrhage, focal choroiditis, serous retinal detachments and peripapillary angiomatous lesions (11-15). Discrete white retinal or choroidal lesions ranging from 1/6 to 2 DD, and well-defined retinal opacifications with features of multiple retinal arteriolar occlusions have been considered as rare posterior segment manifestations of ocular bartonellosis (9).

Vascular-occlusive events have been revealed at the site of the chorioretinal lesions (9). Our case had bilateral prominent perivenous chorioretinal lesions ranging ½ to 2 DD associated with perivenous fibrosis and occlusions of the vessels. Severe retinal phlebitis with venular occlusions has been reported in ocular bartonellosis (16). However, our case had no signs of intraocular inflammation including vitritis, retinitis or vasculitis. The diagnosis of CSD has been established on the basis of history of exposure to cats, clinical signs and symptoms in addition to positive serology tests for *B. henselae* (17).

Serologic testing for *B. henselae* has shown as highly sensitive and specific for immunocompetent patients (18). Polymerase chain reaction has been recommended only for cases where the diagnosis remains suspicious or for immunocompromised patients (19). The diagnosis of ocular bartonellosis in our case was extremely likely, yet based on history of close contact with cats and a highly positive titer for *B. henselae* IgG.

Cat-scratch disease is considered self-limiting, and treatment is recommended depending on the manifestation of the infection, the immune status and the patient's age (20, 21). Our case did not receive any



treatment due to the inactivity of the lesions and absence of any signs of intraocular inflammation. Besides, she was young and otherwise healthy. The case was followed by six monthly follow-ups for three years.

In summary, we describe unusual perivenous chorioretinal lesions associated with fibrous bands along the vessel wall; changes in vascular caliber and occlusion of the vessels make this case noteworthy what we recognized as a rare case of ocular bartonellosis with posterior segment manifestation in the absence of intraocular inflammation.

CONCLUSIONS

B. henselae should be seriously considered in the differential diagnosis of perivascular chorioretinal lesions in the absence of intraocular inflammation.

DISCLOSURE

Conflicts of Interest: None declared.

REFERENCES

1. Diddi K, Chaudhry R, Sharma N, Dhawan B. Strategy for identification & characterization of Bartonella henselae with conventional & molecular methods. Indian J Med Res. 2013 Feb;137(2):380-7. PMID: 23563383
2. Liu M, Ferrandez Y, Bouhsira E, Monteil M, Franc M, Boulouis HJ, Biville F. Heme binding proteins of Bartonella henselae are required when undergoing oxidative stress during cell and flea invasion. PLoS One. 2012;7(10):e48408. PMID: 23144761
3. Chomel BB, Abbott RC, Kasten RW, Floyd-Hawkins KA, Kass PH, Glaser CA, Pedersen NC, Koehler JE. Bartonella henselae prevalence in domestic cats in California: risk factors and association between bacteremia and antibody titers. J Clin Microbiol. 1995 Sep;33(9):2445-50. PMID: 7494043
4. Chomel BB, Boulouis HJ, Breitschwerdt EB, Kasten RW, Vayssier-Taussat M, Birtles RJ, Koehler JE, Dehio C. Ecological fitness and strategies of adaptation of Bartonella species to their hosts and vectors. Vet Res. 2009 Mar-Apr;40(2):29. PMID: 19284965
5. Biancardi AL, Curi AL. Cat-scratch disease. Ocul Immunol Inflamm. 2014 Apr;22(2):148-54. PMID: 24107122
6. Cunningham ET, Koehler JE. Ocular bartonellosis. Am J Ophthalmol. 2000 Sep;130(3):340-9. PMID: 11020414
7. Roe RH, Michael Jumper J, Fu AD, Johnson RN, Richard McDonald H, Cunningham ET. Ocular bartonella infections. Int Ophthalmol Clin. 2008 Summer;48(3):93-105. PMID: 18645403
8. Terrada C, Bodaghi B, Conrath J, Raoult D, Drancourt M. Uveitis: an emerging clinical form of Bartonella infection. Clin Microbiol Infect. 2009 Dec;15 Suppl 2:132-3. PMID: 19548998
9. Ormerod LD, Dailey JP. Ocular manifestations of cat-scratch disease. Curr Opin Ophthalmol. 1999 Jun;10(3):209-16. PMID: 10537781
10. Curi AL, Machado D, Heringer G, Campos WR, Lamas C, Rozental T, Gutierrez A, Orefice F, Lemos E. Cat-scratch disease: ocular manifestations and visual outcome. Int Ophthalmol. 2010 Oct;30(5):553-8. PMID: 20668914
11. Ormerod LD, Skolnick KA, Menosky MM, Pavan PR, Pon DM. Retinal and choroidal manifestations of cat-scratch disease. Ophthalmology. 1998 Jun;105(6):1024-31. PMID: 9627652
12. Metz CH, Buer J, Bornfeld N, Lipski A. Bilateral Bartonella henselae neuroretinitis with stellate maculopathy in a 6-year-old boy. Infection. 2012 Apr;40(2):191-4. PMID: 21826435
13. Solley WA, Martin DF, Newman NJ, King R, Callanan DG, Zacchei T, Wallace RT, Parks DJ, Bridges W, Stenberg P Jr. Cat scratch disease: Posterior segment manifestations. Ophthalmology. 1999 Aug;106(8):1546-53. PMID: 10442903
14. Fish RH, Hogan RN, Nightingale SD, Anand R. Peripapillary angiomas associated with cat-scratch neuroretinitis. Arch Ophthalmol. 1992 Mar;110(3):323. PMID: 1543446
15. Cunningham ET, Jr, McDonald HR, Schatz H, Johnson RN, Ai E, Grand MG. Inflammatory mass of the optic nerve head associated with systemic Bartonella henselae infection. Arch Ophthalmol. 1997 Dec;115(12):1596-7. PMID: 9400801
16. Díaz-Valle D, Toledano Fernández N, Arteaga Sánchez A, Miguelez Sanchez R, Pascual Allen D. Severe retinal phlebitis in ocular bartonellosis. Arch Soc Esp Oftalmol. 2003 Apr;78(4):223-6. PMID: 12743848
17. Suhler EB, Lauer AK, Rosenbaum JT. Prevalence of serologic evidence of cat scratch disease in patients with neuroretinitis. Ophthalmology. 2000 May;107(5):871-6. PMID: 10811077
18. Chu BC, Tam VT. A serologically proven case of cat-scratch disease presenting with neuroretinitis. Hong Kong Med J. 2009 Oct;15(5):391-3. PMID: 19801700
19. Labalette P, Bermond D, Dedes V, Savage C. Cat-Scratch disease neuroretinitis diagnosed by a polymerase chain reaction approach. Am J Ophthalmol. 2001 Oct;132(4):575-6. PMID: 11589885
20. Curi AL, Machado D, Heringer G, Campos WR, Lamas C, Rozental T, Gutierrez A, Orefice F, Lemos E. Cat-scratch disease: ocular manifestations and visual outcome. Int Ophthalmol. 2010 Oct;30(5):553-8. PMID: 20668914
21. Prutsky G, Domecq JP, Mori L, Bebeko S, Matzumura M, Sabouni A, Shahrour A, Erwin PJ, Boyce TG, Montori VM, Malaga G, Murad MH. Treatment outcomes of human bartonellosis: a systematic review and meta-analysis. Int J Infect Dis. 2013 Oct;17(10):e811-9. PMID: 23602630