

Medical Hypothesis, Discovery &Innovation Ophthalmology Journal



Prevention of Corneal Neovascularization; a Preliminary Experimental Study in Rabbits

Ali Kasiri ¹, Mohammad Sadegh Mirdehghan ¹, Fereydoun Farrahi ¹, Farshad Ostadian ¹, Mostafa Feghhi ¹, Mehdi Reza Ghomi ¹, Aram Mohammad Jafari ¹, Atefeh Mahdian Rad ¹, Niusha Kasiri ²

Epub: Jan 1, 2020

ABSTRACT

The purpose of this study was to compare the effects of propranolol, timolol and bevacizumab with betamethasone to prevent corneal neovascularization (CNV) in rabbits. This study was performed on 28 male rabbits. CNV was induced by three 7-0 silk sutures 2 mm long and 1 mm distal to the limbus. Animals were randomly divided into 4 groups of propranolol + betamethasone, timolol + betamethasone and bevacizumab + betamethasone and betamethasone alone. Eye drops were started from the first day of study. On 7th, 14th, 21st, 28th, 35th and 42nd days, vascular progression, time of neovascularization and vascular area were evaluated and compared with the control group (betamethasone alone). There was a significant reduction in the area of neovascularization in the timolol and bevacizumab groups compared to the control group (P-value = 0.05, P=0.047, respectively). Also, regarding vascular progression, there was a significant decrease in the timolol and bevacizumab groups (P-value = 0.014, P=0.002, respectively). Regarding delayed onset of neovascularization, there was a significant difference in the timolol and bevacizumab group in rabbits (P-value = 0.04, P=0.00, respectively). In conclusion, the use of timolol and bevacizumab drops besides betamethasone can delay neovascularization and decrease the length of corneal vascularization in rabbits.

KEY WORDS

Corneal Neovascularization; Propranolol; Timolol; Bevacizumab; Betamethasone

Copyright © 2020, Author(s). This is an open-access article distributed under the terms of the Creative Commons Attribution-Non Commercial 4.0 International License (http://creativecommons.org/licenses/by-nc/4.0/) which permits copy and redistribute the material just in noncommercial usages, provided the original work is properly cited.

Correspondence to: Ali Kasiri MD, Ophthalmology Department, Infectious Ophthalmic Research Center, Ahvaz Jundishapur University of Medical Sciences, Ahvaz, Iran. E-mail: alikasiri343@gmail.com

How to cite this article: Kasiri A, Mirdehghan MS, Farrahi F, Ostadian F, Feghhi M, Ghomi MR, Mohammad-Jafari A, Mahdian Rad A, Kasiri N. Prevention of Corneal Neovascularization; a Preliminary Experimental Study in Rabbits. Med Hypothesis Discov Innov Ophthalmol. 2020 Spring; 9(1): 47-55.

INTRODUCTION

The cornea is a clear and avascular structure essential to create a proper anterior refractive surface [1]. Corneal disease is the third most common cause of impaired vision worldwide. Although the prevalence and incidence of corneal neovascularization (CNV) are unknown globally, it is predictable that 1.4 million people develop CNV yearly, and vision loss occurs in 12% of them [2]. CNV is caused by a variety of etiologies, such as hereditary diseases, contact lens hypoxia, inflammatory conditions, chemical burns, stem cell

deficit, allergies, ocular trauma, infectious keratitis, autoimmune diseases and corneal transplant rejection [3]. Neovascularization of the cornea involves sprouting of new vessels, especially of the capillaries and venules around the cornea. Development of new and uncontrolled vessels in the eye is an important process in the pathogenesis of various types of eye diseases including Herpes virus keratitis, diabetic retinopathy, and age-related macular degeneration, as well as chemical and physical injuries [4].

¹ Department of Ophthalmology, Faculty of Medicine, Infectious Ophthalmic Research Center, Ahvaz Jundishapur University of Medical Sciences, Ahvaz, Iran

² Medical student, Ahvaz Jundishapur University of Medical Sciences Ahvaz, Iran



In the pathogenesis of CNV, the balance between proangiogenic and anti-angiogenic factors disrupted, which induces expression of Vascular endothelial growth factor (VEGF) [5]. The VEGF factor and its dependent molecules seem to play a key role in signal regeneration of the neovascularization process [6]. Various medications or surgeries are used in the management of CNV. There are several methods available for the management of CNV including corticosteroids, cyclosporine, bevacizumab, ranibizumab, non-steroidal anti-inflammatory drugs, systemic methotrexate and thalidomide [7]. These treatments have side effects and sometimes patients are not satisfied with these medications. In the recent years, there has been a great interest in the management of CNV by anti-VEGF subconjunctival and intra-stromal) [2]. Bevacizumab (monoclonal anti-VEGF) is commonly used for the treatment of CNV pre- and postoperatively [8]. Bevacizumab is widely used for the treatment of various diseases such as colorectal cancers. Intravitreal injection of bevacizumab is used in the treatment of macular degeneration, choroidal neovascularization and diabetic retinopathy [9, 10]. Early injection of bevacizumab may inhibit CNV, while late injection of bevacizumab may not alter infiltration and macrophage cannot prevent expression of VEGF, VEGFR1 and VEGFR2 on corneal vessels [11].

Propranolol is a non-selective beta-adrenergic receptor blocker commonly used in cardiovascular diseases such as ventricular tachyarrhythmia and hypertension. In some studies, propranolol has been shown to have anti-angiogenic and vasoconstrictive effects by inhibiting vascular factors such as VEGF and Fibroblastic growth factor (FGF), making it a target for treatment and control of retinal neovascular diseases [12]. Due to presence of VEGF receptors on the surface of corneal endothelial cells, the possibility of drug effects on corneal endothelial cells has been suggested [13]. Timolol and propranolol are similar in some aspects as both of them are non-selective beta-adrenergic antagonists. The mechanism by which these medicines act on neovascularization regression is mainly indefinite. Nevertheless, these medicines are thought to act over VEGF signaling, vasoconstriction and vascular endothelial cell apoptosis [14, 15].

Steroids are commonly used in ophthalmology as a potent anti-inflammatory agent. They are mainly inhibited by phospholipase enzyme and thus by the

arachidonic acid pathway (reduced production of prostaglandins). Some prostaglandins exert indirect anticoagulant effects [16]. Some previous studies on CNV have been performed using propranolol, timolol and bevacizumab [12, 15, 17, 18]. Owing to pivotal role of corneal transparency and avascularity in optimal visual quality, this study aimed to compare the effect of propranolol, timolol and bevacizumab with betamethasone in prevention of CNV in rabbits.

METHODS

This experimental animal study was performed on 28 male rabbits weighing 1500-1900 grams and aged one year approximately (Animal Care Center of Ahvaz Jundishapur University of Medical Sciences). Animals were kept individually in standard cages at optimal room temperature with appropriate ventilation and fed with pellet feed and water for a week to adapt to the new environment. They were kept under twelve hours of light and twelve hours of darkness. The animal's right eye selected for the study. All tenets of the Declaration of Helsinki regarding animal studies were considered. The study was approved by the Ethics Committee of Ahvaz Jundishapur University of Medical Sciences (Code, IORC-9702).

At first, animals were sedated using intramuscular injection of ketamine (Ketalar; Par Pharmaceutical Co, Inc., The USA) (20mg/kg) and xylazine (Xylazine; Pantex Holland B.V) (2mg/kg). The evaluation was performed by an ophthalmology resident using a slit lamp (Topcon SL-5D; Kogaku Kikai K. K., Tokyo, Japan). Induction of CNV was performed by three loose vertical sutures with 7-0 silk (Supasil, Supa Medical Devices, Iran) approximately 2 mm long and 1 mm distal to the limbus in three areas. All surgeries performed by one person (MS.M.). Ciprofloxacin eye drops 0.3% (Ciplex; Sina Darou Laboratories Co) were used every six hours for 2 weeks to prevent ocular infection. Rabbits were randomly divided into 4 groups including control group (betamethasone 0.1%, 3 times daily) Sina Darou (Betasonate; Laboratories Co). (Pranol; Tolid Daru propranolol Co) group (betamethasone 0.1%, 3 times daily + propranolol 10mg/mL, times daily), timolol (betamethasone 0.1% drops 3 times daily + timolol 0.5% drops, 3 times daily) (Timolol; Sina Darou Laboratories Co) and bevacizumab Genetech, Inc.) group (betamethasone 0.1% drops 3 times daily + bevacizumab drops 4 mg/mL, 2 times daily) and continued until initiation



neovascularization up to 6 weeks. Rabbits were examined on 7th, 14th, 21st, 28th, 35th and 42nd days. In each examination photography was performed using a CANON Camera (5D, MARK3, JAPAN). Progression of intra-corneal vessels was assessed in each examination. The length of vascular advancement (the closest distance from the vessels to the limbus) (millimeter; mm) and the level of corneal vascular area (square millimeter; mm²) (corneal area with vessels) were measured with the help of a Cursor. All images were evaluated using ImageJ software version 1.49 (Image processing, NIH, Bethesda, Maryland). Descriptive statistics were used for analysis, including mean and standard deviation (SD) for quantitative variables and relative percentages and frequencies for qualitative variables. A Chi-square test was used to assess the association between quantitative variables. Data analysis was performed using SPSS 22 software (SPSS Inc., IBM Corporation., Platform Java, Type: statistical analysis).

RESULTS

CNV occurred in the study groups at different weeks. Figure 1 shows actual mean of vascular progression, the time of neovascularization and vascular area in all four groups. At the end of study, vascular progression, the time of neovascularization and vascular area were evaluated in all the four groups compared to the control group (betamethasone

alone). All the three variables (area, length, and time) were recorded in all four groups and compared with each other (Table 1). In this study, the area of vessels in the propranolol + betamethasone, timolol +betamethasone, and bevacizumab + betamethasone groups were compared to the control group (betamethasone alone). There was a significant difference between the three study groups and the control group regarding reduction in the area of neovascularization in rabbits, which showed a significant decrease in the timolol and bevacizumab groups (Table 2) (P-value = 0.05, 0.047). On the 42nd day of study, comparison of the study groups regarding the length of neovascularization showed significantly less progression in timolol and bevacizumab study groups (P-value=0.014, Pvalue=0.002) (Table 3). Regarding delayed onset neovascularization in the three study groups compared to the control group (betamethasone alone), there was a significant difference between the propranolol, timolol and bevacizumab groups compared to the control group (P-value = 0.04, 0.00, and 0.00, respectively) (Table 4). Figures 2, 3, 4, 5 show the progression and area of CNV in the study groups at 7th, 21st and 42nd days of study. In the last photo of each figure (42nd day) specifically in the control group, a dominant increase of length and area of CNV is seen.

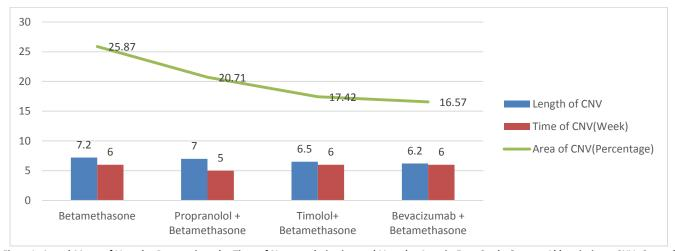

Figure1: Actual Mean of Vascular Progression, the Time of Neovascularization and Vascular Area in Four Study Groups. Abbreviations: CNV: Corneal Neovascularization; Length of CNV: Mean in millimeter.



PREVENTION OF CORNEAL NEOVASCULARIZATION

Table1: Mean Rank of Three Variables of Corneal Neovascularization in the Four Study Groups

	Groups	Number	Mean Rank
Time; days	Betamethasone	7	5.64
	Propranolol + Betamethasone	7	12.50
	Timolol + Betamethasone	7	20.64
	Bevacizumab + Betamethasone	7	19.21
	Total	28	
Area; square millimeter	Betamethasone	7	23.64
	Propranolol + Betamethasone	7	15.64
	Timolol + Betamethasone	7	10.07
	Bevacizumab + Betamethasone	7	8.64
	Total	28	
Length; millimeter	Betamethasone	7	21.29
	Propranolol + Betamethasone	7	18.29
	Timolol + Betamethasone	7	10.50
	Bevacizumab + Betamethasone	7	7.93
	Total	28	

Table 2: Reduction in the Area of Corneal Neovascularization (percentage) in the Three Study Groups Compared to the Control Group.

(I) groups	(II) groups	Mean Difference	p-value	95% Confidence Interval	
				Lower Bound	Upper Bound
Betamethasone	Propranolol + Betamethasone	5.14	0.085	-3.63	13.91
	Timolol + Betamethasone	8.71	0.050	-0.06	17.49
	Bevacizumab + Betamethasone	9.29	0.047	0.51	18.06

P value less than 0.05 in bold.

Table 3: Length of Corneal Neovascularization (millimeter) in the Three Study Groups Compared to the Control Group.

(I) groups	(II) groups	Mean Difference	p-value	95% Confidence Interval	
				Lower Bound	Upper Bound
Betamethasone	Propranolol + Betamethasone	0.25	0.67	-0.37	0.88
	Timolol + Betamethasone	0.75	0.014	0.12	1.38
	Bevacizumab + Betamethasone	0.92	0.002	0.29	1.55

P value less than 0.05 in bold.

Table 4: Delayed Onset Corneal Neovascularization in the Three Study Groups Compared to the Control Group.

(I) groups	(II) groups	Mean Difference	p-value	95% Confidence Interval	
				Lower Bound	Upper Bound
Betamethasone	Propranolol + Betamethasone	-0.86	0.04	-1.71	0
	Timolol + Betamethasone	-1.71	0.00	-2.57	-0.86
	Bevacizumab + Betamethasone	-1.57	0.00	-2.42	-0.72

P value less than 0.05 in bold.



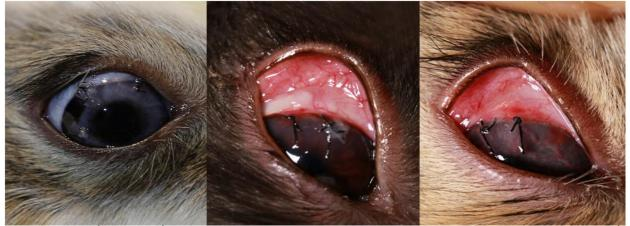

Figure 2: Control Group: 7th, 21st and 42nd Days of Study; Significant Progression of Area and Length of corneal neovascularization (CNV) in 42nd Day of Study.

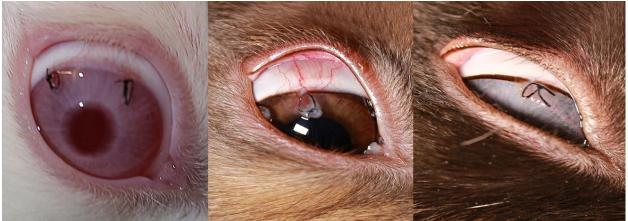

Figure 3: Propranolol Group: 7th, 21st and 42nd Days of Study; Progression of Area and Length of corneal neovascularization (CNV) in 42nd Day of Study Compared to the Control Group.

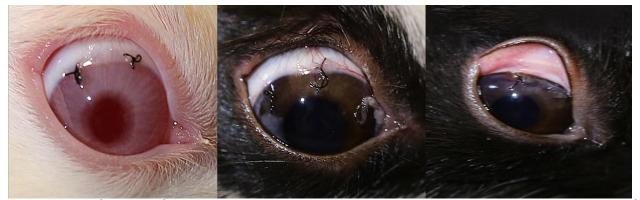

Figure 4: Timolol group: 7th, 21st and 42nd Days of Study; Significant Less Progression of Area and Length of corneal neovascularization (CNV) in 42nd Day of Study Compared to the Control and Propranolol Groups.



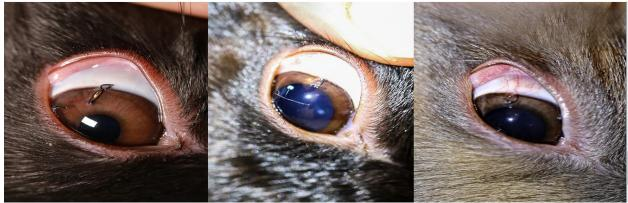

Figure 5: Bevacizumab Group: 7th, 21st and 42nd Days of Study; Significant Less Progression of Area and Length of CNV in 42nd Day of Study Compared to Control and Propranolol Groups

DISCUSSION

There was a significant decrease in the area of neovascularization in the timolol and bevacizumab groups (P-value = 0.05, and 0.047, respectively). Regarding length of CNV, there was a significantly less progression in the timolol and bevacizumab groups (Pvalue = 0.014, and 0.002, respectively). Regarding delayed onset of CNV, a significant difference in the propranolol, timolol and bevacizumab group was observed (P-value = 0.04, 0.00, and 0.00, respectively). Imbalance in angiogenesis is an underlying mechanism for neovascularization. Vascular endothelial growth factor is one of the elements associated with neovascularization. Many VEGF inhibitors have been used for retinal and some corneal disorders. One of important VEGF inhibitors is bevacizumab. Because of the efficiency of bevacizumab as an anti-VEGF, it has been considered as a potential management choice for neovascularization on the cornea [19]. Bevacizumab prevents interaction between VEGF-A and its receptors (VEGFR-1 and VEGFR-2). Rocher et al. found a comparable result to our study in gerbils. Compared to the control group, subconjunctival injection of a 150 kDa rat anti-VEGF antibody (0.02 mL 10μg/mL) reduced the neovascularization area by more than 20%, while topical application (10µg/mL) reduced it by 15% [20]. Given the presence of VEGF receptors on the surface of corneal endothelial cells, the possibility of drug effects on corneal endothelial cells has been suggested [21, 22]. Luis de Redin et al. evaluated the effect of bevacizumab-loaded albumin nanoparticles in a rat model of CNV. Results established by histopathological analysis clearly revealed that eyes treated with nanoparticles displayed lower levels of fibrosis, inflammation and edema [23]. Baradaran-Rafii A et al. conducted a study to compare Adiponectin versus bevacizumab eye drops for the

treatment of CNV during 14 days. Results showed reduction of CNV in both groups but more in Adiponectin [24]. Sahan B et al. compared the inhibitory effects of dovitinib and bevacizumab for the treatment of CNV in a rat model and showed a statistically significant decrease in the percentage of CNV in all the treatment groups, which was not statistically significant in the percentage of CNV between bevacizumab and bevacizumab +dovitinib groups [25]. Study of Xu X et al. on prevention of CNV by subconjunctival injection of bevacizumab loaded thermosensitive hydrogels in rabbits confirmed the effect of bevacizumab in the treatment of CNV. They also suggested that proposed Ava-PECE hydrogel might be a capable vehicle for the treatment of CNV [26]. Lopes GJA et al. showed the inhibitory effect of topical application and subconjunctival injection of bevacizumab without any significant difference on CNV in rabbits after chemical burning of the cornea [27]. Huang J et al. concluded that combined Dexamethasone and Avastin (bevacizumab) by supramolecular hydrogel exhibited an advantage over Avastin monotherapy approach, which might be a promising alternative therapy for inflammatory CNV [28], which is similar to our results as we used combined betamethasone and bevacizumab. Sella R et al. and Gal-Or O et al. conducted compared the efficacy of topical and Subconjunctival Aflibercept with Bevacizumab for the prevention of CNV in a rat model. They concluded that aflibercept effectively inhibits CNV model of chemical burn-induced neovascularization and has more efficacy compared to bevacizumab [29, 33]. These two studies confirmed the effect of anti-VEGF agents in the treatment of CNV, but on the other side showed a less effect of bevacizumab. Moreover, Ozdemir O et al. revealed that both subconjunctival and topical administrations bevacizumab prevent CNV and reduce inflammation and fibroblast activity in a rat model. Also, they did not find



significant differences between subconjunctival injection and topical administration of bevacizumab [30], which is consistent with a meta-analysis performed by Papathanassiou M et al. They concluded that both topical and subconjunctival bevacizumab accomplish a significant decrease in the area of CNV [31]. In this study, CNV was induced by alkali burn, but we used corneal suturing to induce the CNV. Our study was in the line with abovementioned studies in part which showed the effect of anti-VEGF agents, specifically bevacizumab, in the treatment of CNV.

Side effects of timolol include blinking, burning, staining, itching, redness or pain in the eye and headaches [32]. with Propranolol its anti-vascularization vasoconstriction effects and also inhibition of VEGF and FGF might control retinal neovascular diseases [34]. However, Filippi L et al. reported two patients with CNV due to Stevens-johnson syndrome complications, who did not respond to steroids and cyclosporine well. They showed a positive effect of propranolol eye drops in the treatment of CNV, which is in line with the present study [35]. The results of our study can provide useful information for effective improvement or prevention of CNV. In the study of Simavli et al. in 24 eyes of 24 mice, neovascularization of the cornea was induced using NaOH. They showed that the mean percentage of CNV in the first group (treated with normal saline drops) was 59%, in the second group (treated with dexamethasone drops) 25.5%, in the third group (treated with propranolol 1 mg/mL drops) 68.9% and in the fourth group (treated with propranolol 0.5 mg/mL drops) 50.4%. There was no significant difference between the third and fourth groups with the first group. Whereas the second group had significantly less CNV area than the other groups. They concluded that topical propranolol at a dose of 1 and 0.5mg/mL did not affect NaOH-induced CNV in mice [12]. Similar to the present study, no significant reduction in neovascularization treatment with propranolol was observed in mice, which confirms the results of our study. However, propranolol combined with betamethasone eye drop delayed CNV onset compared with betamethasone eye drop alone. Kasiri et al. conducted a study to inhibit CNV by timolol in the rabbit model. Neovascularization was induced in the

Kasiri et al. conducted a study to inhibit CNV by timolol in the rabbit model. Neovascularization was induced in the eyes of 20 rabbits and then divided into two groups; the timolol group received 0.5% timolol eye drops twice daily, and the control group received saline drops two times per day for two weeks. The mean CNV area after 7 days was significantly lower in the timolol group than the saline group (P <0.001). After 2 weeks, the mean CNV in the timolol group were 1.33 ± 0.85 and 2.06 ± 1.73 ,

correspondingly (P = 0.315). After the first week of treatment, timolol significantly reduced CNV compared to controls [15]. which is consistent with the current study regarding the efficacy of timolol in improvement and prevention of CNV.

Furthermore, Öner et al. randomly divided 20 rats with silver nitrate induced CNV into four groups. The control group received artificial tears twice daily, the second group received subconjuctival bevacizumab in the first, fourth and seventh days, and the other two groups received topical bevacizumab at doses of 4 and 12.5 mg/mL twice weekly. The results showed that the mean percentage of CNV was 63% in the control group, 30% in the injected bevacizumab group and 27% and 26% in the other two groups. In this study, a significant difference was observed between the control and other groups (p <0.01). They concluded that subconjunctival injection and topical administration of bevacizumab are effective and safe in the control of CNV [17]. It is consistent with our results which showed that bevacizumab and timolol were effective in decreasing neovascularization area (Pvalue: 0.05,0.047) and decreasing neovascularization length (P-value: 0.014, 0.002)compared betamethasone as a control group.

In a case-series study on 5 patients by Felix Bock to evaluate the effect of bevacizumab on CNV, patients with invasive CNV were treated with conventional bevacizumab eye drops (0.5 mg/mL) for 6 months. In this study, neovascularization decreased significantly in all patients with bevacizumab, which is consistent with our study [18]. Moreover, Mohammad Dastjerdi evaluated the efficacy and safety of bevacizumab to treat CNV. He evaluated 10 eyes of 10 patients and followed them for 6 months. Their results showed safety and efficacy of bevacizumab in reducing CNV, which is similar to ours [8].

One of the innovations of this study was the use of medications concomitantly with betamethasone, to compare the efficacy of these drugs (propranolol, timolol and bevacizumab drops) with the control group (betamethasone alone). Other innovations in this study were the timing of drug administration at baseline as well as not removing sutures as an angiogenic stimulatory factor. We had some limitations. This study was performed with a relatively small number of laboratory animals. Other limitations of this study include failure to evaluate antibiotic susceptibility and drug resistance, failure to evaluate side effects, and severity of symptoms. Further clinical trials may indicate the efficacy of these drugs in human more clearly. Therefore, further controlled studies are needed to understand the effects



of propranolol, timolol and bevacizumab eye drops in the treatment of CNV.

CONCLUSION

Timolol and bevacizumab eye drops could delay and inhibit neovascularization and decrease the length of CNV in rabbits. Further controlled studies are needed to understand the effects of propranolol, timolol and bevacizumab eye drops in the treatment of CNV.

DISCLOSURE

Ethical issues have been completely observed by the authors. All named authors meet the International Committee of Medical Journal Editors (ICMJE) criteria for authorship of this manuscript, take responsibility for the integrity of the work as a whole, and have given final approval for the version to be published. No conflict of interest has been presented. Funding/Support: None. The datasets analyzed during this study are available from the corresponding author on reasonable request.

ACKNOWLEDGMENTS

We acknowledge the Deputy Vice-Chancellor of Research Affairs of Ahvaz Jundishapur University of Medical Sciences for financial support and the Research Consultation Center (RCC) for technical assistance.

REFERENCES

- Sridhar MS. Anatomy of cornea and ocular surface. Indian J Ophthalmology. 2018;66(2):190.
- Feizi S, Azari AA, Safapour S. Therapeutic approaches for corneal neovascularization. Eye Vis (Lond). 2017;4:28. doi: 10.1186/s40662-017-0094-6 pmid: 29234686
- Lee DS, Kim MK, Wee WR. Biometric risk factors for corneal neovascularization associated with hydrogel soft contact lens wear in Korean myopic patients. Korean J Ophthalmol. 2014;28(4):292-7. doi: 10. 3341/kjo.2014.28.4.292 pmid: 25120337
- Gimenez F, Suryawanshi A, Rouse BT. Pathogenesis of herpes stromal keratitis--a focus on corneal neovascularization. Prog Retin Eye Res. 2013;33:1-9. doi: 10.1016/j.preteyeres.2012.07.002 pmid: 22892644
- Azar DT. Corneal angiogenic privilege: angiogenic and antiangiogenic factors in corneal avascularity, vasculogenesis, and wound healing (an American Ophthalmological Society thesis). Trans Am Ophthalmol Soc. 2006;104:264-302. pmid: 17471348
- Chen P, Yin H, Wang Y, Wang Y, Xie L. Inhibition of VEGF expression and corneal neovascularization by shRNA targeting HIF-1alpha in a mouse model of closed eye contact lens wear. Mol Vis. 2012;18:864-73. pmid: 22511848
- Gupta D, Illingworth C. Treatments for corneal neovascularization: a review. Cornea. 2011;30(8):927-38. doi: 10.1097/ICO.0b013e318201405a pmid: 21389854

- Dastjerdi MH, Al-Arfaj KM, Nallasamy N, Hamrah P, Jurkunas UV, Pineda R, 2nd, et al. Topical bevacizumab in the treatment of corneal neovascularization: results of a prospective, open-label, noncomparative study. Arch Ophthalmol. 2009;127(4):381-9. doi: 10.1001/archophthalmol.2009.18 pmid: 19365012
- Chang JH, Garg NK, Lunde E, Han KY, Jain S, Azar DT. Corneal neovascularization: an anti-VEGF therapy review. Surv Ophthalmol. 2012;57(5):415-29. doi: 10.1016/j.survophthal.2012.01.007 pmid: 22898649
- Erdurmus M, Totan Y. Subconjunctival bevacizumab for corneal neovascularization. Graefes Arch Clin Exp Ophthalmol. 2007;245(10):1577-9. doi: 10.1007/s00417-007-0587-4 pmid: 17458556
- 11. Chen WL, Chen YM, Chu HS, Lin CT, Chow LP, Chen CT, et al. Mechanisms controlling the effects of bevacizumab (avastin) on the inhibition of early but not late formed corneal neovascularization. PLoS One. 2014; 9(4):e94205. doi: 10.1371/journal.pone. 0094205 pmid: 24714670
- Simavli H, Erdurmus M, Terzi EH, Bucak YY, Onder HI, Kukner AS. The effect of beta receptor blockade through propranolol on corneal neovascularization. J Ocul Pharmacol Ther. 2014;30(8):650-6. doi: 10.1089/ jop.2013.0238 pmid: 24983781
- Rusovici R, Sakhalkar M, Chalam KV. Evaluation of cytotoxicity of bevacizumab on VEGF-enriched corneal endothelial cells. Mol Vis. 2011;17:3339-46. pmid: 22219629
- 14. Cho YK, Shin EY, Uehara H, Ambati B. The Effect of 0.5% Timolol Maleate on Corneal(Lymph)Angiogenesis in a Murine Suture Model. J Ocul Pharmacol Ther. 2018;34(5):403-9. doi: 10.1089/jop.2017.0119 pmid: 29757062
- Kasiri A, Ghomi MR, Feghhi M, Farrahi F, Mirdehghan MS, Hedayati H. Topical Timolol Inhibits Corneal Neovascularization in Rabbits. Med Hypothesis Discov Innov Ophthalmol. 2017;6(2):39-43. pmid: 29367933
- Comstock TL, Decory HH. Advances in corticosteroid therapy for ocular inflammation: loteprednol etabonate. Int J Inflam. 2012;2012:789623. doi: 10.1155/2012/789623 pmid: 22536546
- Oner V, Kucukerdonmez C, Akova YA, Colak A, Karalezli A. Topical and subconjunctival bevacizumab for corneal neovascularization in an experimental rat model. Ophthalmic Res. 2012;48(3):118-23. doi: 10. 1159/000337139 pmid: 22538642
- Bock F, Konig Y, Kruse F, Baier M, Cursiefen C. Bevacizumab (Avastin) eye drops inhibit corneal neovascularization. Graefes Arch Clin Exp Ophthalmol. 2008;246(2):281-4. doi: 10.1007/s00417-007-0684-4 pmid: 17934753
- Bhatti N, Qidwai U, Hussain M, Kazi A. Efficacy of topical bevacizumab in high-risk corneal transplant survival. Pak J Med Sci. 2013;29(2):519-22. pmid: 24353568
- 20. Rocher N, Behar-Cohen F, Pournaras JA, Naud MC, Jeanny JC, Jonet L, et al. Effects of rat anti-VEGF antibody in a rat model of corneal graft rejection by topical and



- subconjunctival routes. Mol Vis. 2011;17:104-12. pmid: 21245949
- 21. Gan L, Fagerholm P, Palmblad J. Vascular endothelial growth factor (VEGF) and its receptor VEGFR-2 in the regulation of corneal neovascularization and wound healing. Acta Ophthalmol Scand. 2004;82(5):557-63. doi: 10.1111/j.1600-0420.2004.00312.x pmid: 15453853
- 22. Philipp W, Speicher L, Humpel C. Expression of vascular endothelial growth factor and its receptors in inflamed and vascularized human corneas. Invest Ophthalmol Vis Sci. 2000;41(9):2514-22. pmid: 10937562
- 23. Luis de Redin I, Boiero C, Recalde S, Agueros M, Allemandi D, Llabot JM, et al. In vivo effect of bevacizumab-loaded albumin nanoparticles in the treatment of corneal neovascularization. Exp Eye Res. 2019;185:107697. doi: 10.1016/j.exer.2019.107697 pmid: 31228461
- 24. Baradaran-Rafii A, Ashnagar A, Heidari Keshel S, Jabbehdari S, Baradaran-Rafii G. Regression of corneal neovascularization: Adiponectin versus bevacizumab eye drops. Eur J Ophthalmol. 2019:1120672119874947. doi: 10.1177/1120672119874947 pmid: 31523981
- 25. Sahan B, Ciftci F, Eyuboglu S, Yaba A, Yilmaz B, Yalvac BI. Comparison of the Effects of Dovitinib and Bevacizumab on Reducing Neovascularization in an Experimental Rat Corneal Neovascularization Model. Cornea. 2019;38(9):1161-8. doi: 10.1097/ICO.00000 00000002012 pmid: 31180924
- 26. Xu X, Yu J, Shi H, Zhang J, Li X. Prevention of corneal neovascularization by subconjunctival injection of avastin(R) loaded thermosensitive hydrogels in rabbit model. Int J Pharm. 2018;552(1-2):164-70. doi: 10.1016/j.ijpharm.2018.09.017 pmid: 30217769
- Lopes GJA, Casella AMB, Oguido AP, Matsuo T. Effects of topical and subconjunctival use of bevacizumab on corneal neovascularization in rabbits' eyes. Arq Bras Oftalmol. 2017;80(4):252-6. doi: 10.5935/0004-2749. 20170061 pmid: 28954027
- 28. Huang J, Wang W, Yu J, Yu X, Zheng Q, Peng F, et al. Combination of dexamethasone and Avastin((R)) by

- supramolecular hydrogel attenuates the inflammatory corneal neovascularization in rat alkali burn model. Colloids Surf B Biointerfaces. 2017;159:241-50. doi: 10.1016/j.colsurfb.2017.07.057 pmid: 28800463
- 29. Sella R, Gal-Or O, Livny E, Dachbash M, Nisgav Y, Weinberger D, et al. Efficacy of topical aflibercept versus topical bevacizumab for the prevention of corneal neovascularization in a rat model. Exp Eye Res. 2016;146:224-32. doi: 10.1016/j.exer.2016.03.021 pmid: 27020759
- Ozdemir O, Altintas O, Altintas L, Ozkan B, Akdag C, Yuksel N. Comparison of the effects of subconjunctival and topical anti-VEGF therapy (bevacizumab) on experimental corneal neovascularization. Arq Bras Oftalmol. 2014;77(4):209-13. doi: 10.5935/0004-2749. 20140054 pmid: 25410169
- Papathanassiou M, Theodoropoulou S, Analitis A, Tzonou A, Theodossiadis PG. Vascular endothelial growth factor inhibitors for treatment of corneal neovascularization: a meta-analysis. Cornea. 2013; 32(4):435-44. doi: 10.1097/ICO.0b013e3182542613 pmid: 22668582
- Fraunfelder FT, Fraunfelder FW, Chambers WA. Drug-Induced Ocular Side Effects: Clinical Ocular Toxicology E-Book: Clinical Ocular Toxicology: Elsevier Health Sciences; 2014.
- 33. Gal-Or O, Livny E, Sella R, Nisgav Y, Weinberger D, Livnat T, et al. Efficacy of Subconjunctival Aflibercept Versus Bevacizumab for Prevention of Corneal Neovascularization in a Rat Model. Cornea. 2016; 35(7):991-6. doi: 10.1097/ICO.00000000000000849 pmid: 27124775
- 34. Zheng M, Deshpande S, Lee S, Ferrara N, Rouse BT. Contribution of vascular endothelial growth factor in the neovascularization process during the pathogenesis of herpetic stromal keratitis. J Virol. 2001;75(20):9828-35. doi: 10.1128/JVI.75.20.9828-9835.2001 pmid: 11559816
- Filippi L, de Libero C, Zamma Gallarati B, Fortunato P, Piozzi E. Propranolol eye drops in patients with corneal neovascularization. Medicine (Baltimore). 2018; 97(45):e13002. doi: 10.1097/MD.000000000013002 pmid: 30407290